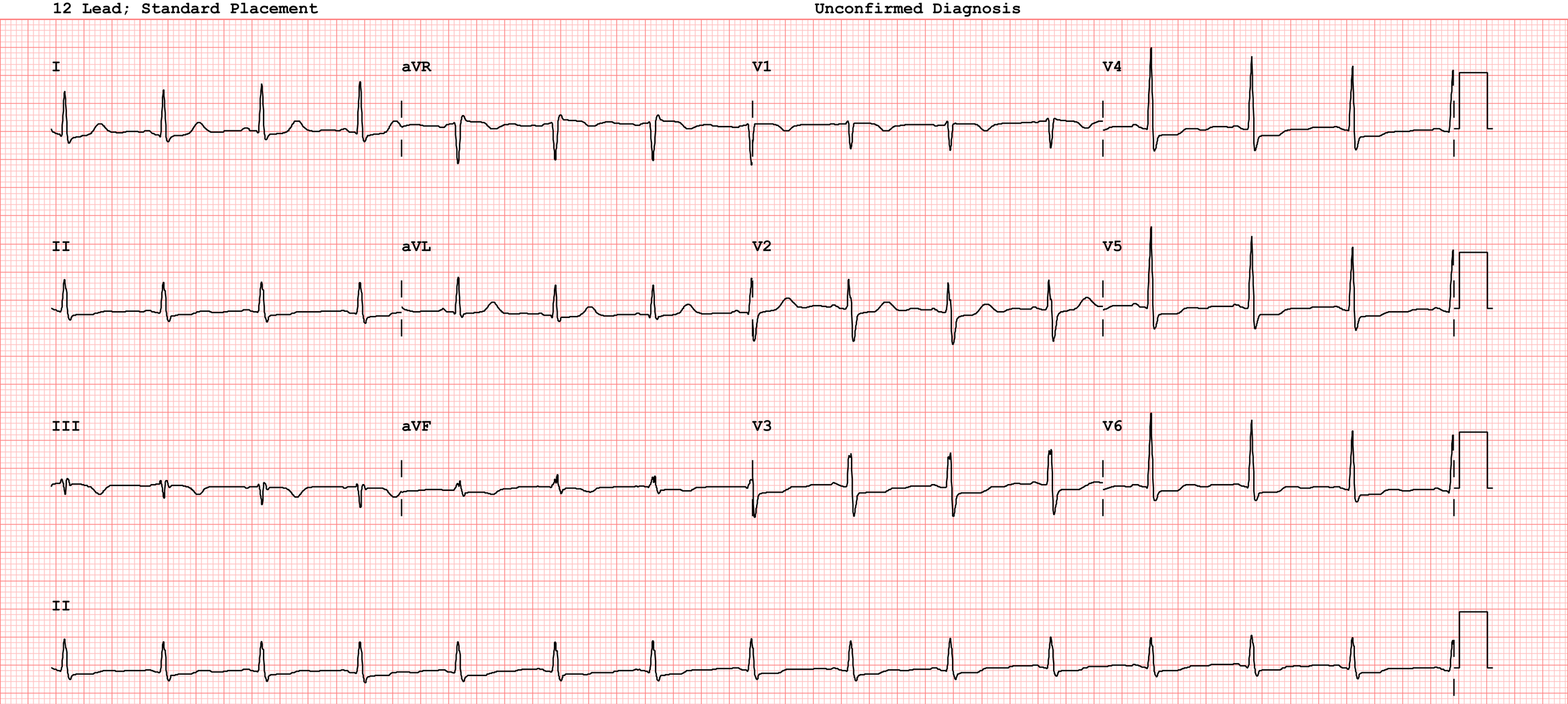
KATHALA SANTHOSHA 10/12/2020 12:45:08

50 Years Female SRINIVASA HEART CENTRE,HNK,WGL.

Rate	85	. SINUS RHYTHM.....normal P axis, V-rate 50- 99
RR	706	. BORDERLINE SHORT PR INTERVAL.....PR int <120mS
PR	119	. NONSPECIFIC REPOL ABNORMALITY, DIFFUSE LEADS.....ST dep, T flat/neg, ant/lat/inf
QRSD	99	
QT	389	
QTcB	463	
QTcF	437	
--AXIS--		
P	19	
QRS	14	
T	-39	

- ABNORMAL ECG -

12 Lead; Standard Placement Unconfirmed Diagnosis



Device: Speed: 25 mm/sec Limb: 10 mm/mV Chest: 10.0 mm/mV F 60~ 0.15-150 Hz 100B CL P?